Case ONH-6	67歳女性 67y, Female
病名 Diagnosis	左後交通動脈瘤(True P-com) Left true posterior communicating artery aneurysm
現病歴 History	頭痛精査で未破裂脳動脈瘤を指摘された。 An unruptured intracranial aneurysm was detected for investigation of headache .
既往歴 Past History	発作性上室性頻拍、脂質異常症 Paroxysmal supraventricular tachycardia, Dyslipidemia
内服薬 Medication	イコサペント酸エチル、ビソプロロールフマル酸 Ethyl icosapentanoate, Bisoprolol fumarate アスピリン100mg、クロピドグレル75mg、ボノプラザン (20日前から開始) Aspirin 100mg, Clopidogrel 75mg and Vonoprazan were started to be administered 20 days prior to the procedure.
家族歴 Family History	特記事項なし None



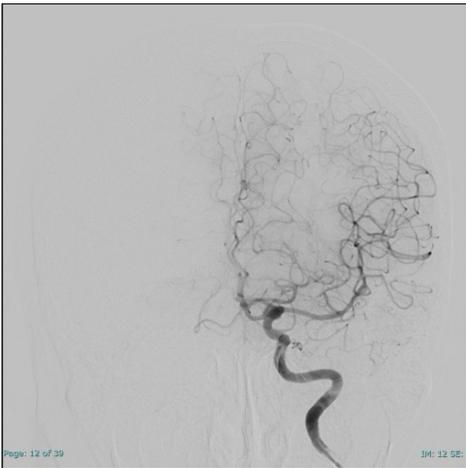

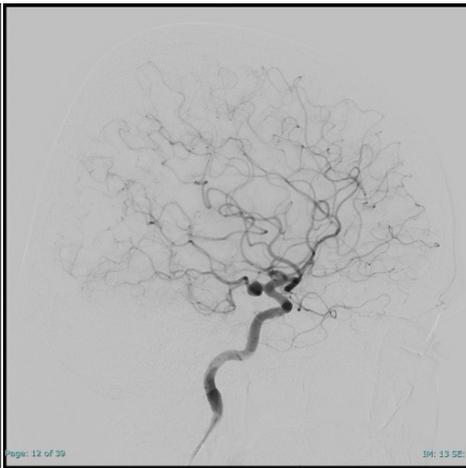

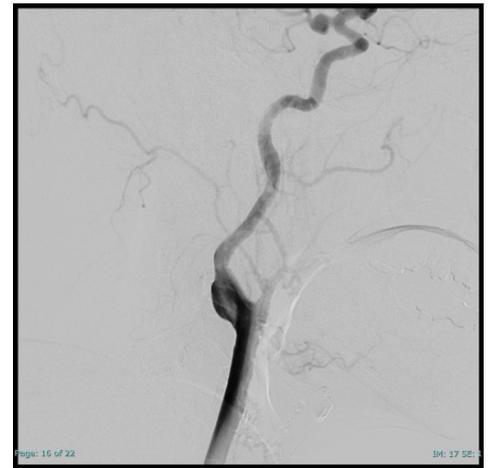

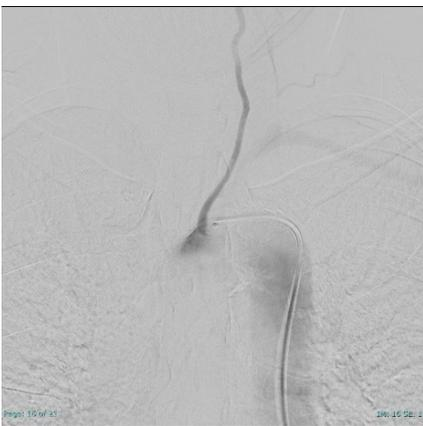

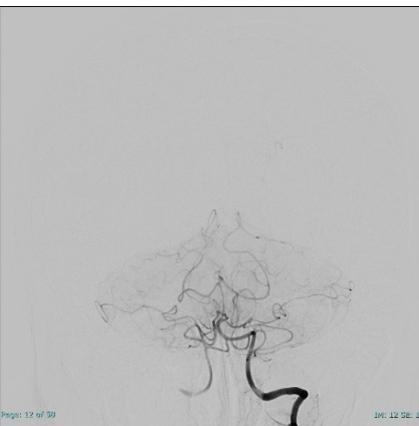

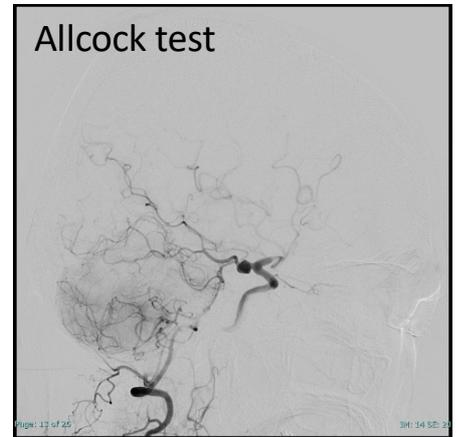

Neck : 6.3mm, Height : 4.5mm, Dome : 7.0mm

