Case KCGH-3	61歳、女性 61y, female
病名 Diagnosis	左横・S状静脈洞部硬膜動静脈瘻 Lt.Transverse・sigmoid dural arteriovenous fistula
現病歴 History	2023年2月から左拍動性耳鳴が出現し、同年5月に頭部MRIで左横・S状静脈洞部硬膜動静脈瘻を疑う所見を認めた。 In February 2023, pulsatile tinnitus in left ear was appeared. A head MRI in May 2023 showed an initial suspicious finding of left transverse-Sigmoid dural arteriovenous fistula.
既往歴 Past History	なし none
内服薬 Medication	なし none
家族歴 Family History	動脈瘤や硬膜動静脈瘻なし No family history of aneurysm/ dural arteriovenous fistulas



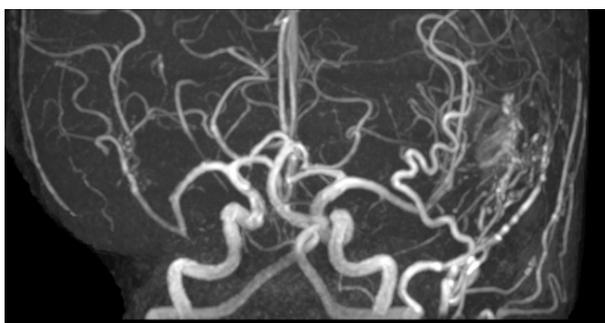

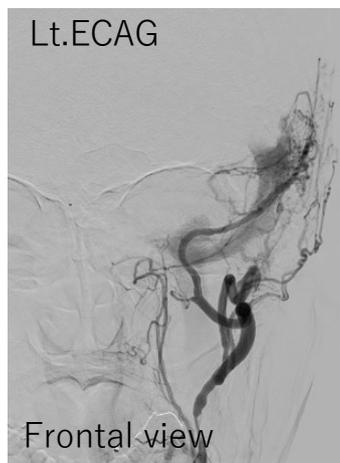

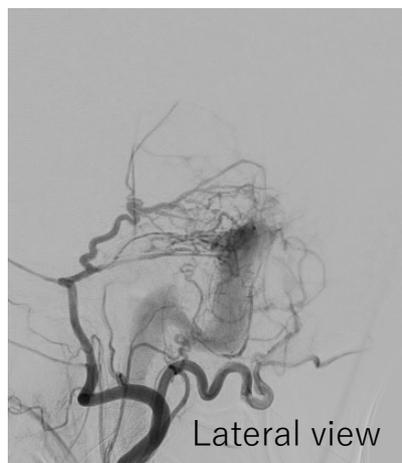

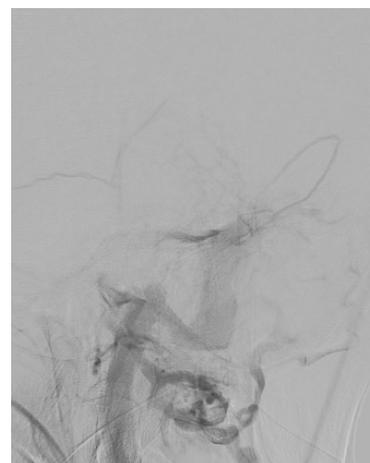

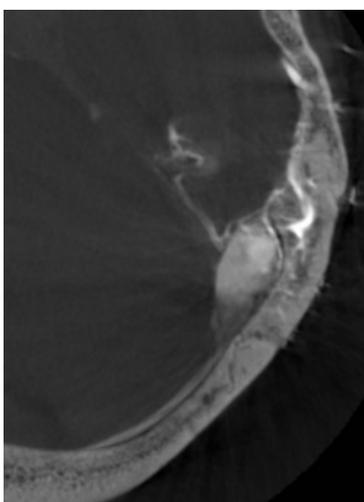

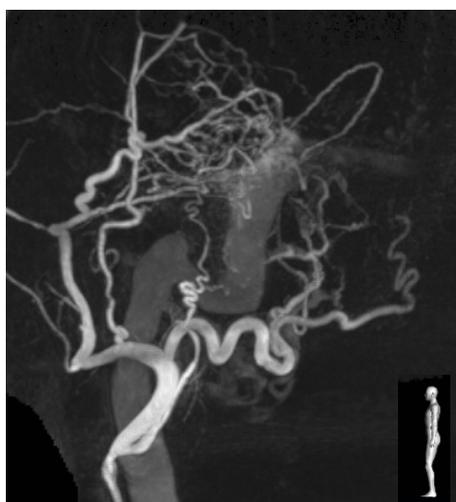

Case KCGH-3	61歳、女性 61y, Female
病名 Diagnosis	左横・S状静脈洞部硬膜動静脈瘻 Lt.Transverse・sigmoid dural arteriovenous fistula



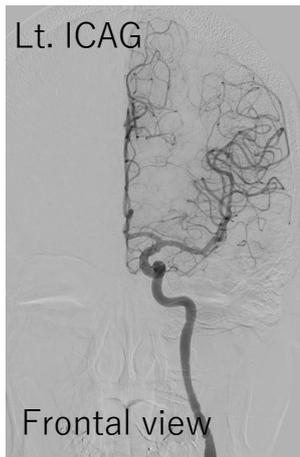

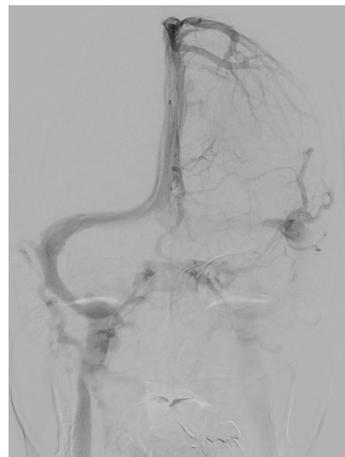

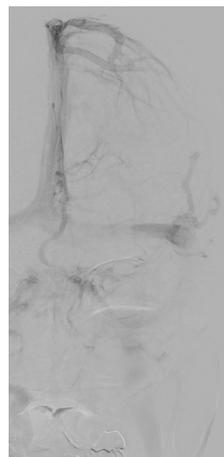

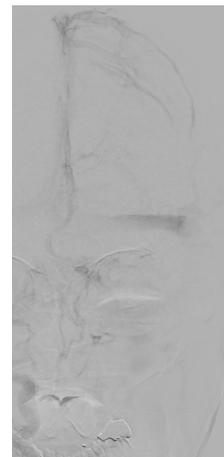

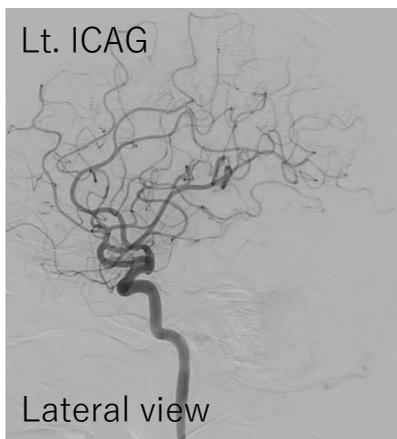

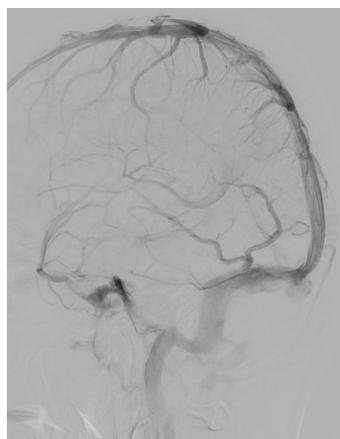

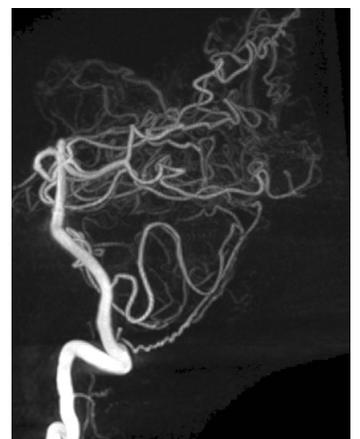

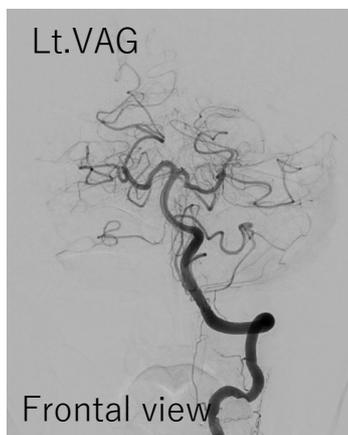

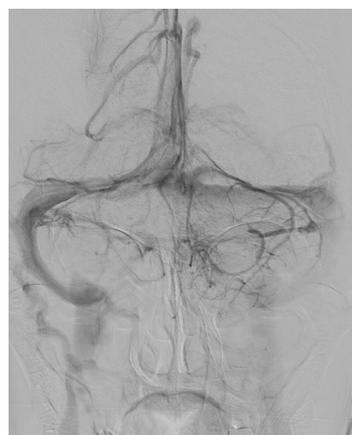

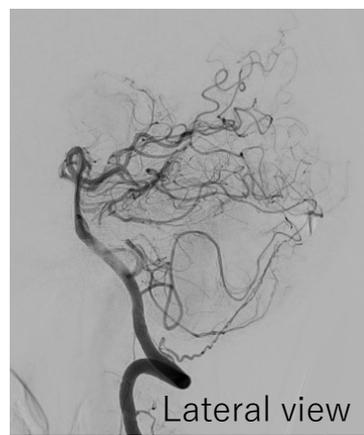

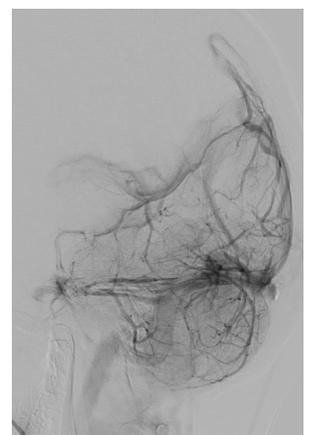

Lt.TS dAVF (Cognard type IIa、 Borden type I)

Feeder :

Lt.MMA petrosquamous branch/petrosal branch/posterior convexity branch

Lt.APhA neuromeningeal branch

Lt.OA transosseous branch/mastoid branch

Lt.VA PMA