Case K1	68歳、女性 68y, female
病名 Diagnosis	左テント部硬膜動静脈瘻 Lt. tentorial dural arteriovenous fistula
現病歴 History	不随意運動の精査でMRIを撮影、皮質静脈拡張を指摘。脳血管撮影で硬膜動静脈瘻を認めた。 Patient underwent MRI for close examination of involuntary movements, revealing cortical venous ectasia. Cerebral angiography revealed a dural arteriovenous fistula.
既往歴 Past History	腎盂腎炎 Pyelonephritis
内服薬 Medication	ドンペリドン、フルスルチアミン塩酸塩 Domperidone, Fursultiamine hydrochloride
家族歴 Family History	母：脳出血 Mother: Intracerebral hemorrhage



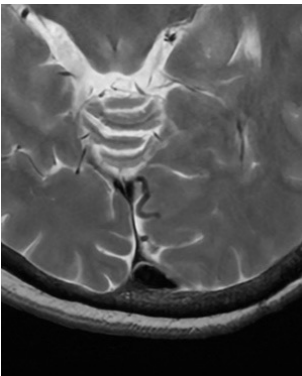

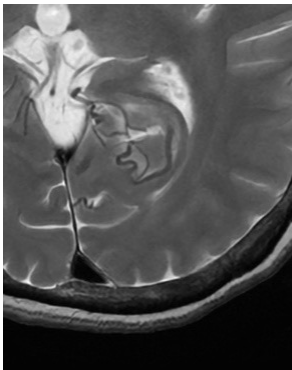

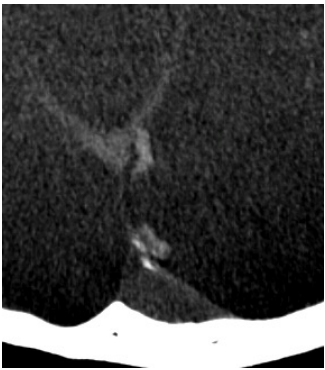

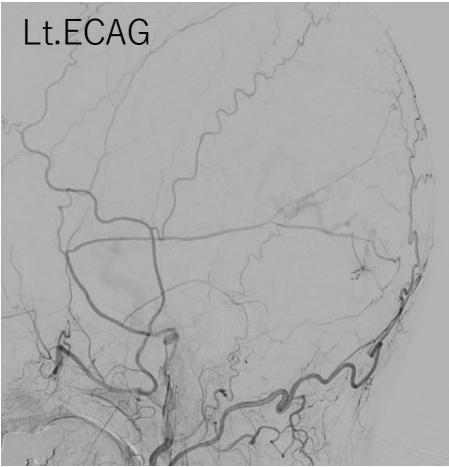

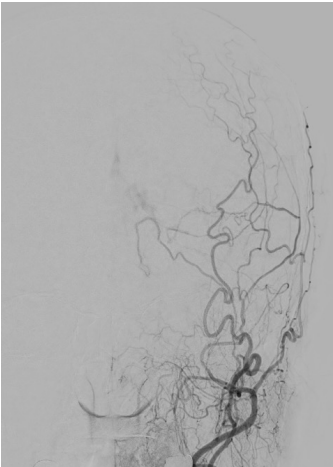

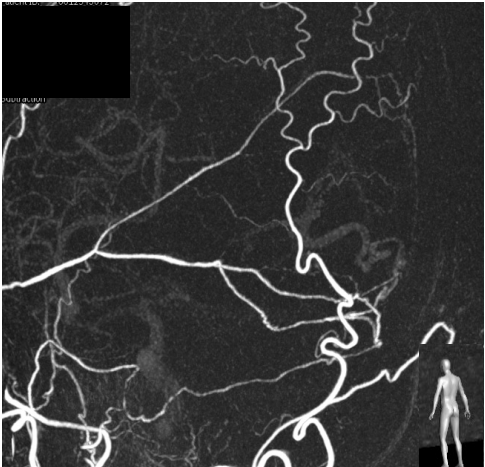

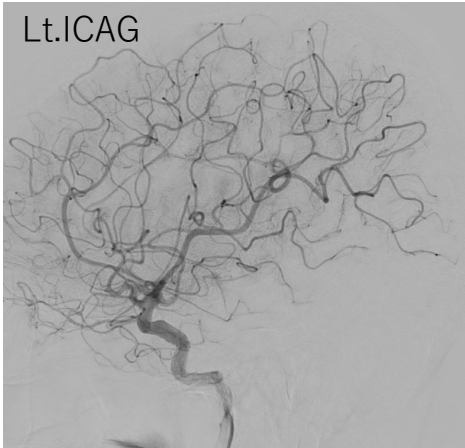

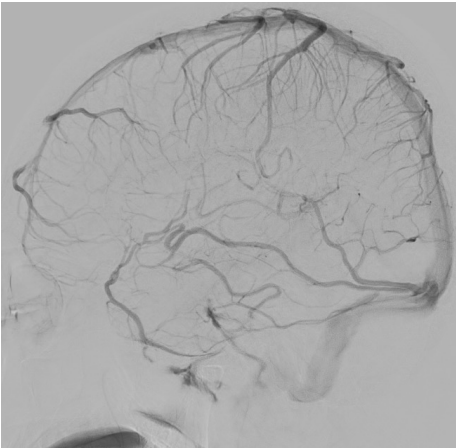

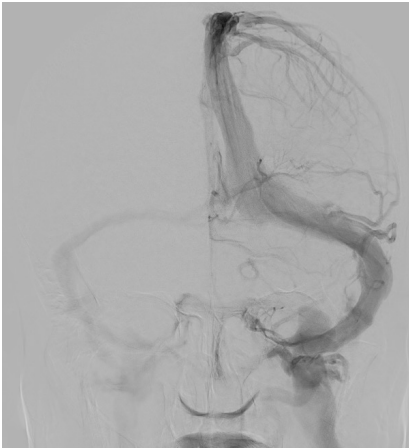

Case K1	68歳、女性 68y, female
病名 Diagnosis	左テント部硬膜動静脈瘻 Lt. tentorial dural arteriovenous fistula



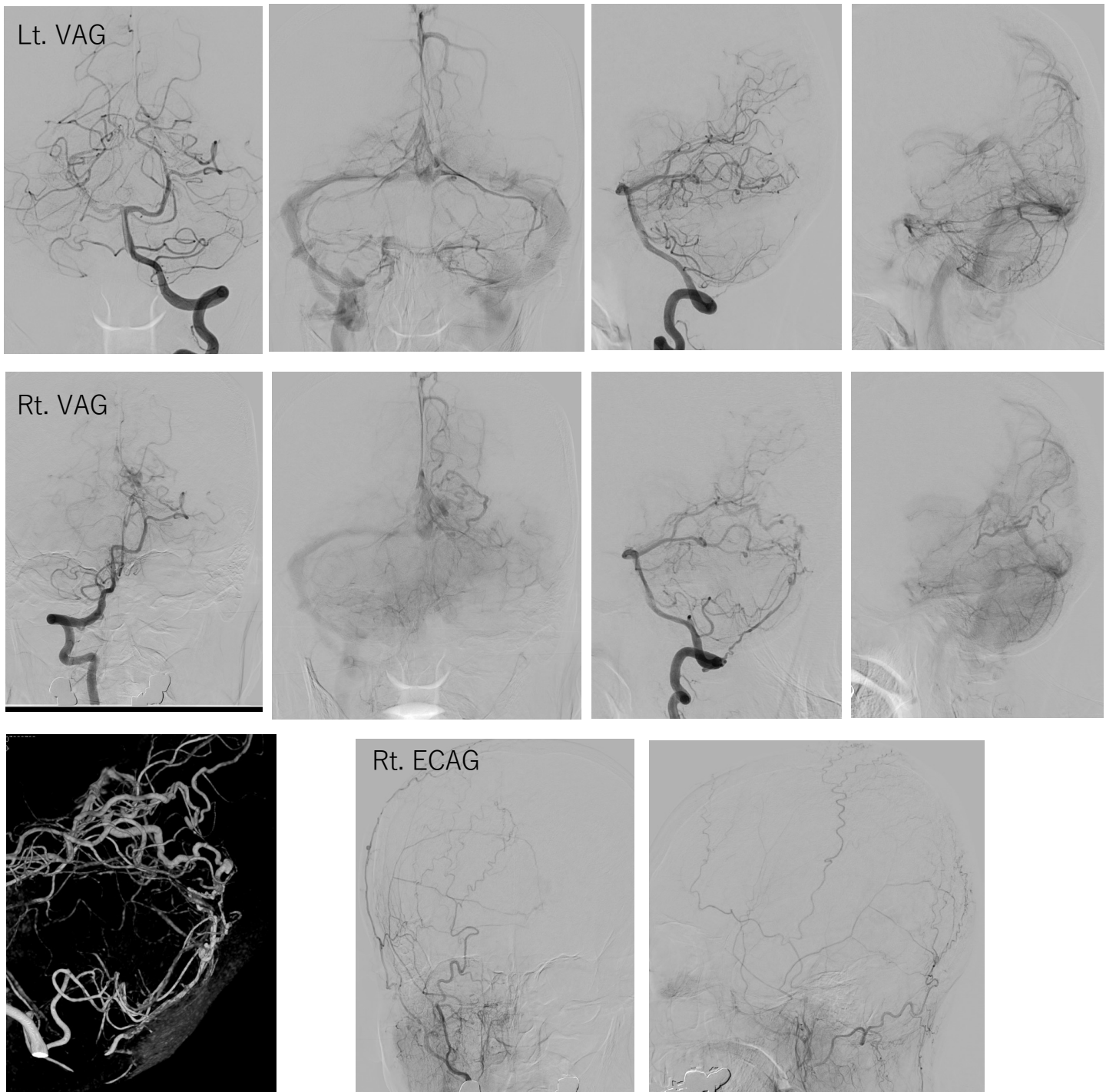

Lt. tentorial dAVF (Cognard type III、Borden type III)

Feeder:

- Lt. MMA petrosquamous branch
- (Rt. MMA posterior convexity branch)
- Lt. posterior meningeal artery

Drainer:

- Cortical vein